

بِسْمِ اللّٰهِ الرَّحْمٰنِ الرَّحِیْمِ

Wrist Joint MRI

Dr. Mohamad Hasan Alkousy
Ass. Professor of Radiology
Sohag University

Anatomy

Sagittal

Figure 7.2.1

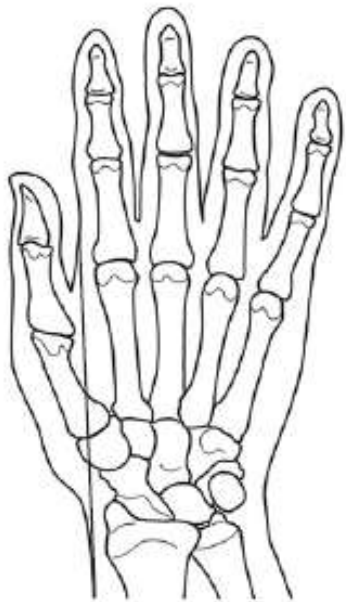

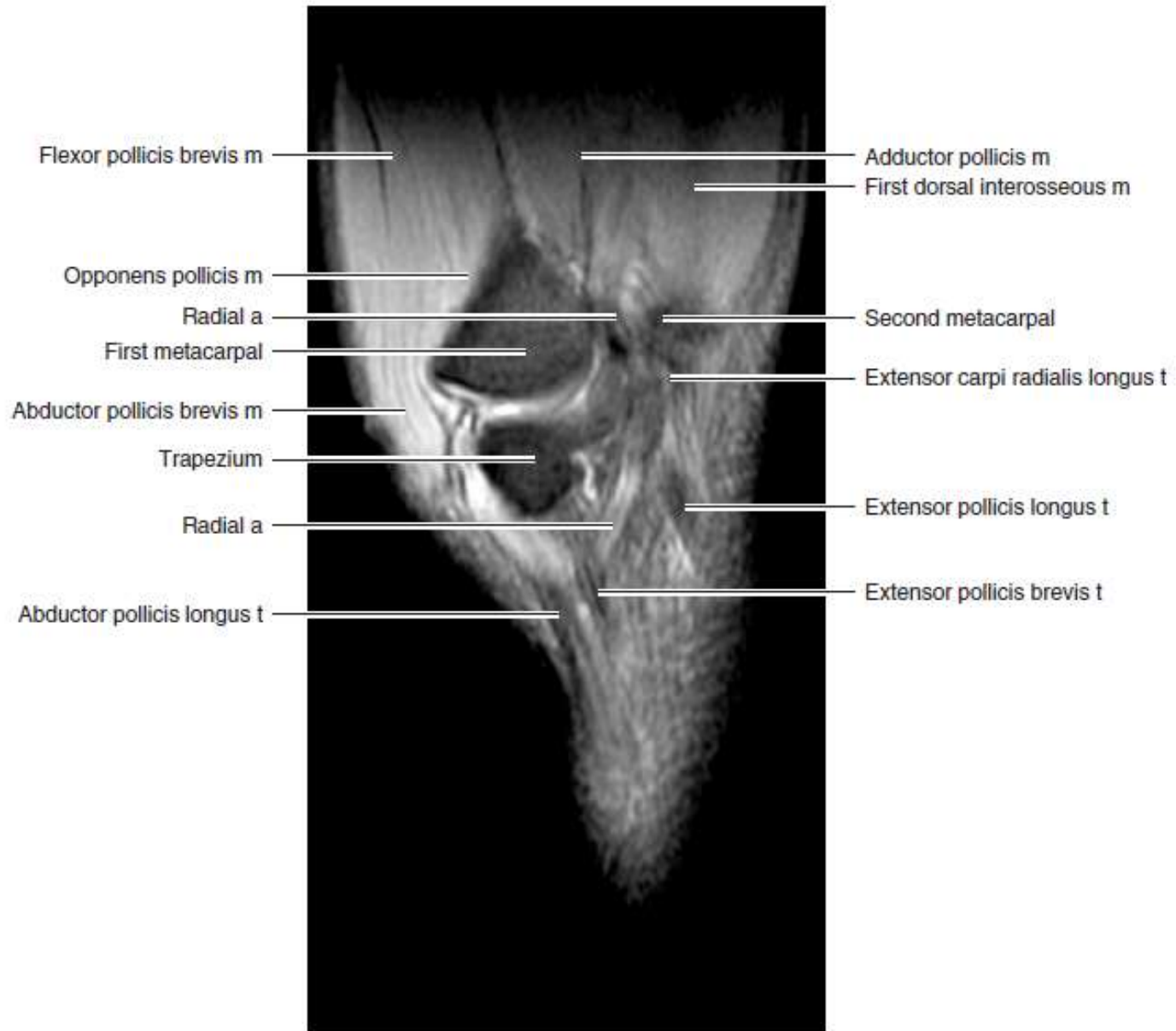

Figure 7.2.2



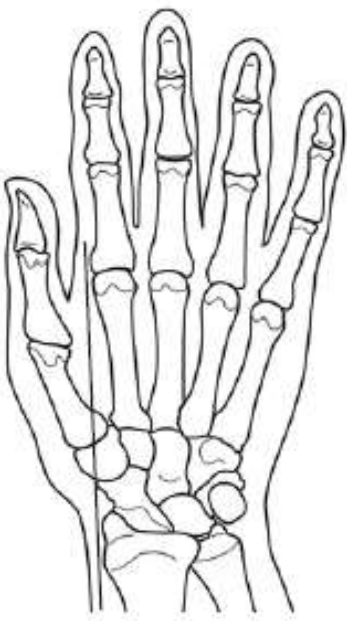

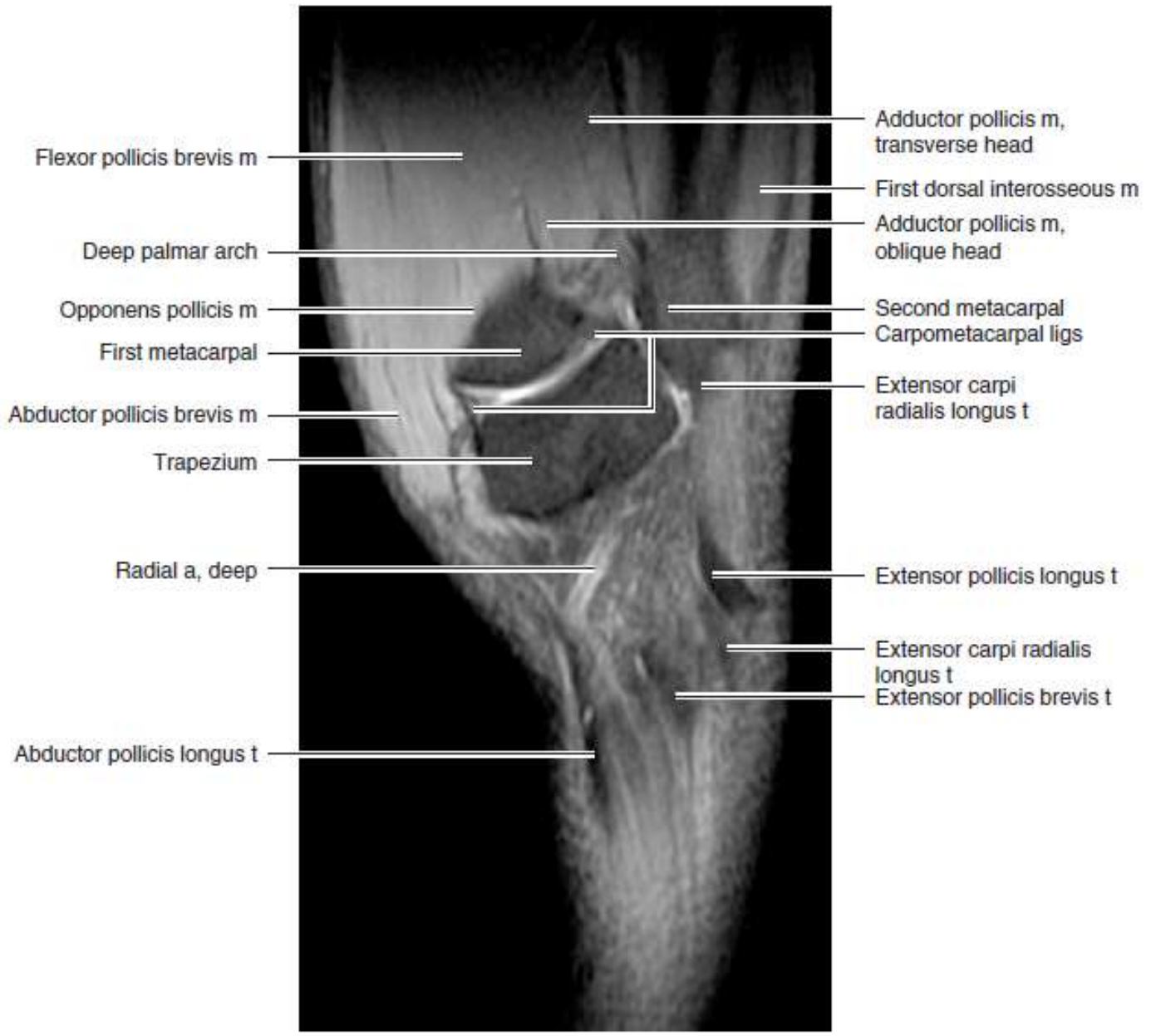

Flexor pollicis brevis m

Deep palmar arch

Opponens pollicis m

First metacarpal

Abductor pollicis brevis m

Trapezium

Radial a, deep

Abductor pollicis longus t

Adductor pollicis m, transverse head

First dorsal interosseous m

Adductor pollicis m, oblique head

Second metacarpal
Carpometacarpal lig

Extensor carpi radialis longus t

Extensor pollicis longus t

Extensor carpi radialis longus t

Extensor pollicis brevis t

Figure 7.2.3

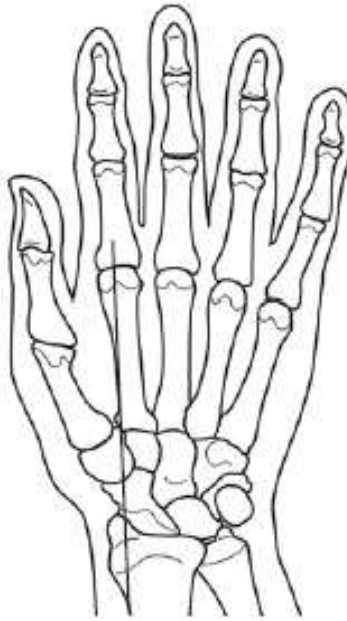

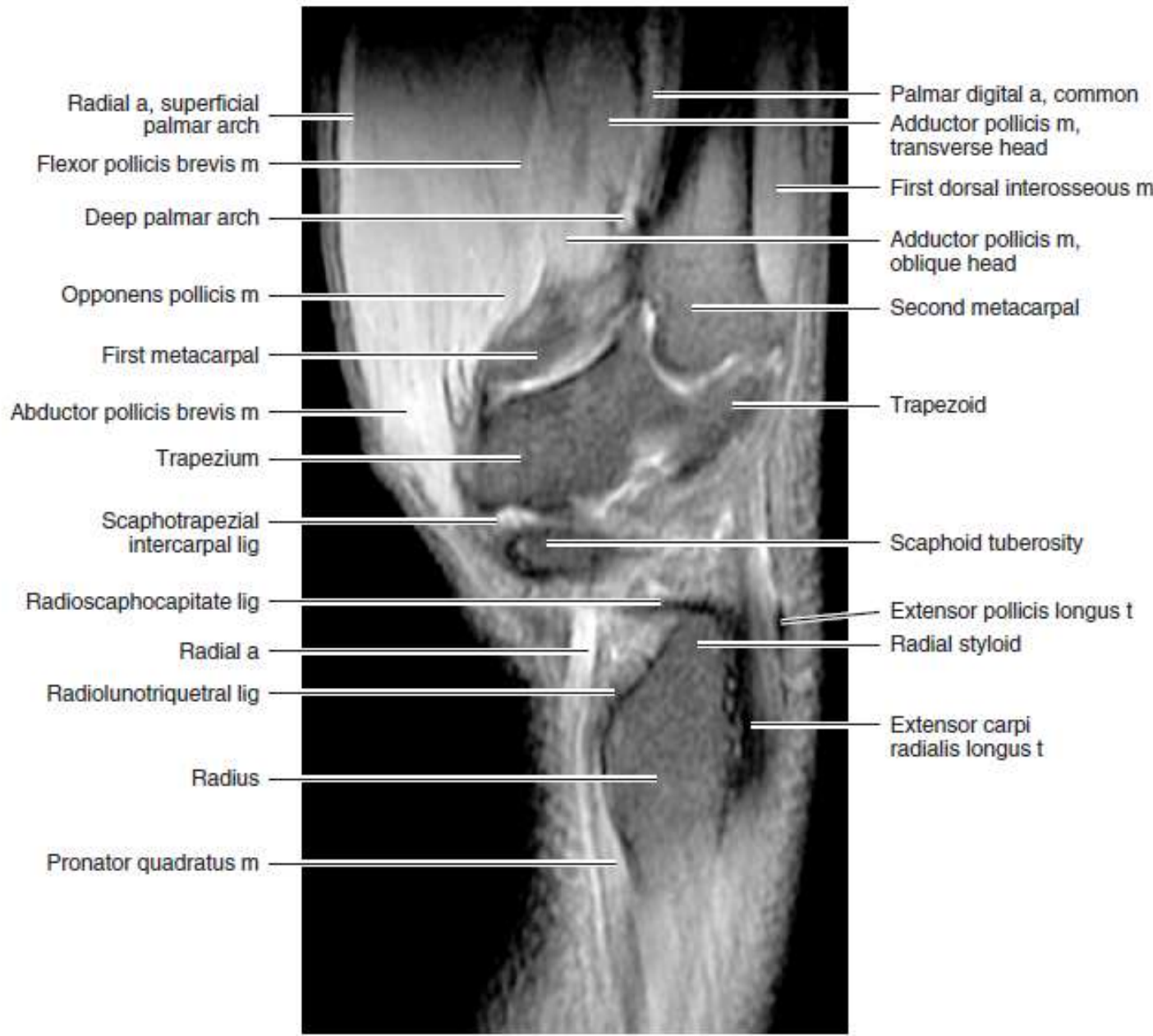

Figure 7.2.4

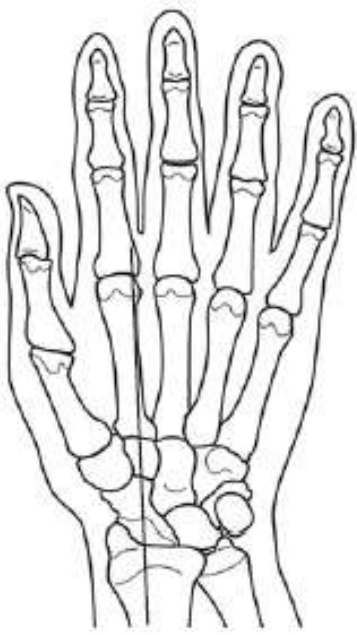

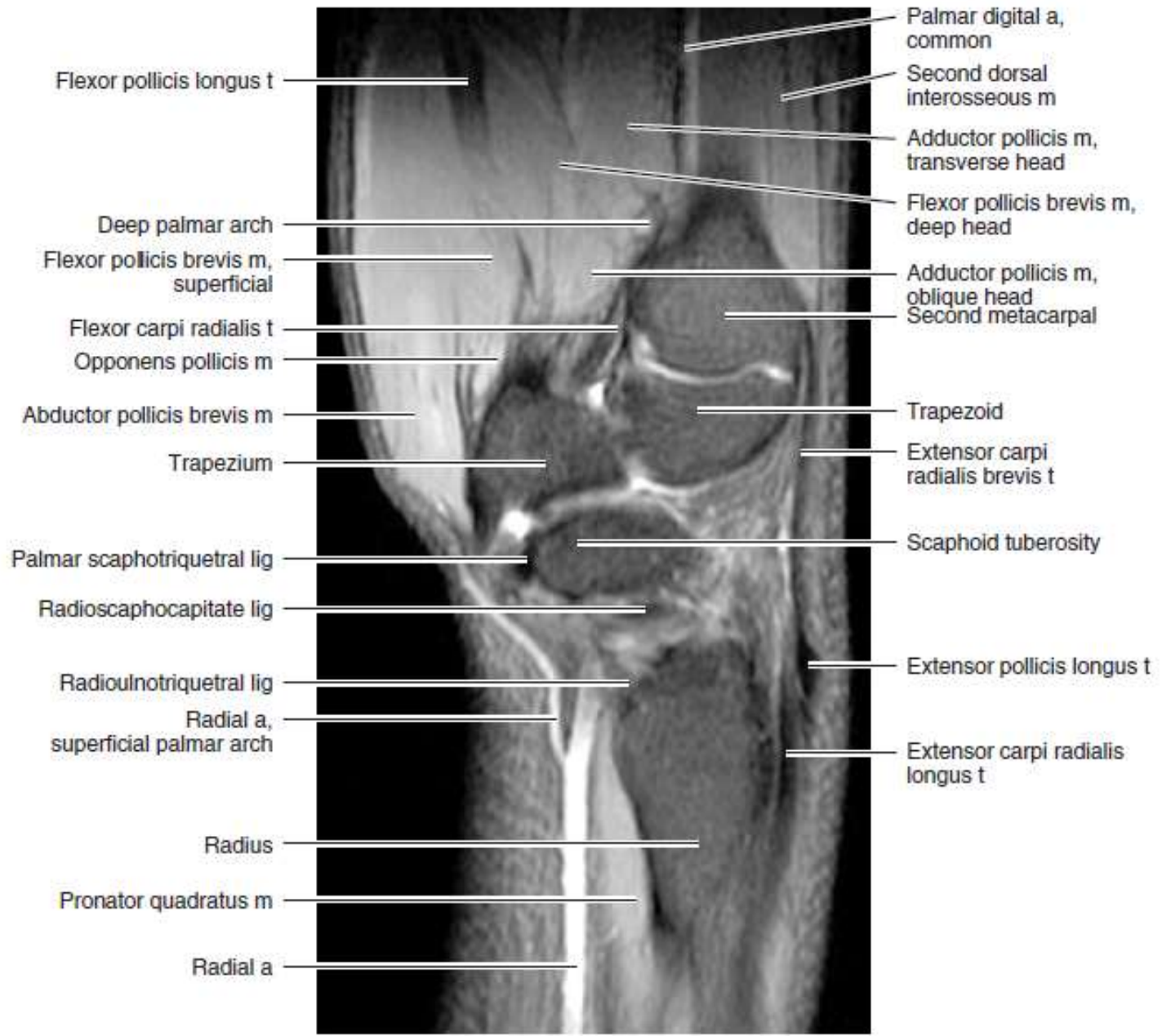

Figure 7.2.5

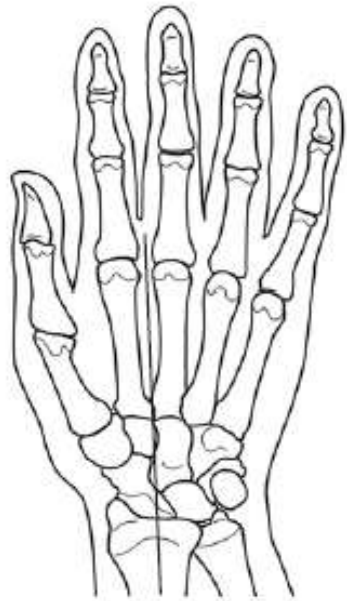

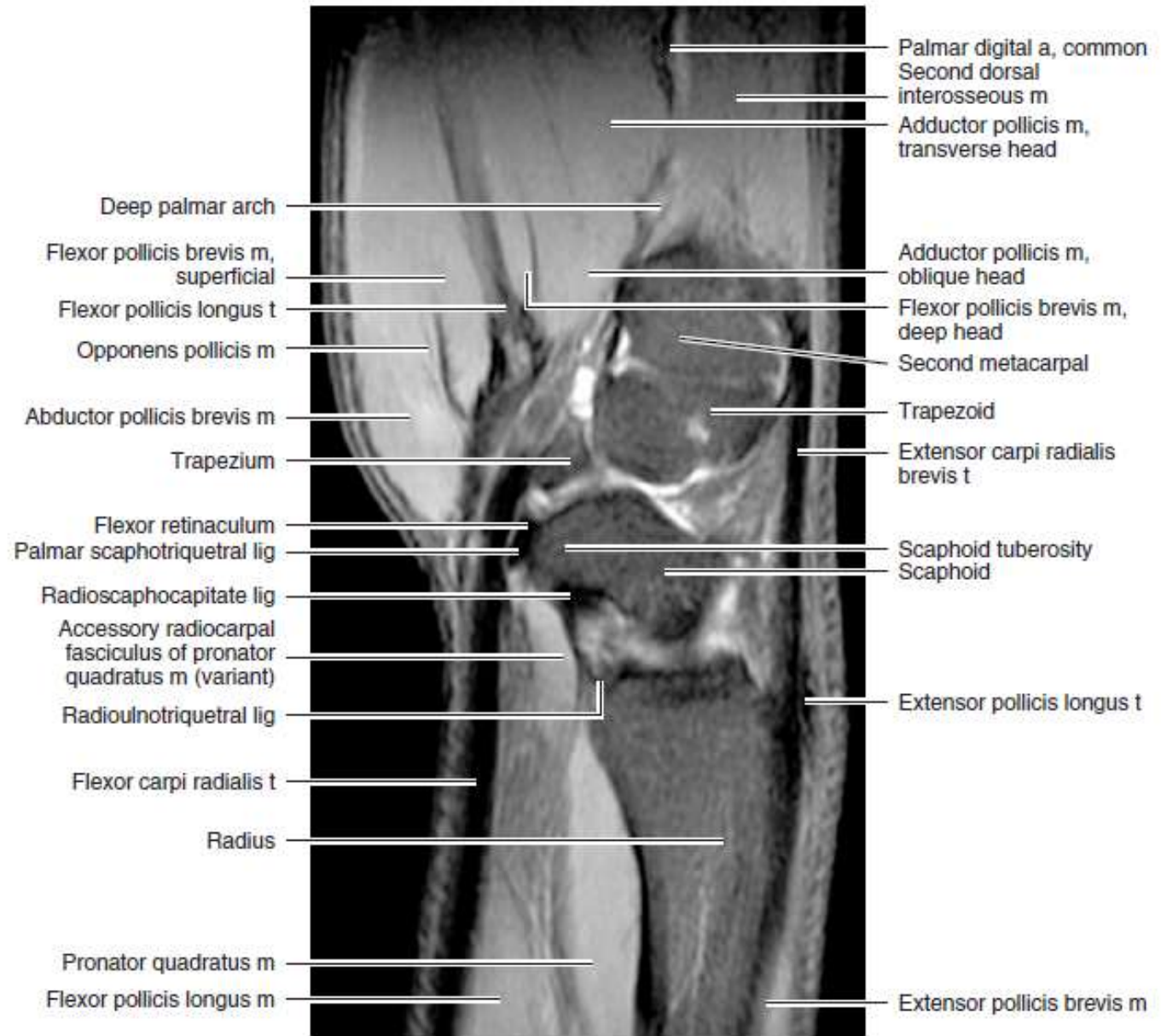

Figure 7.2.6

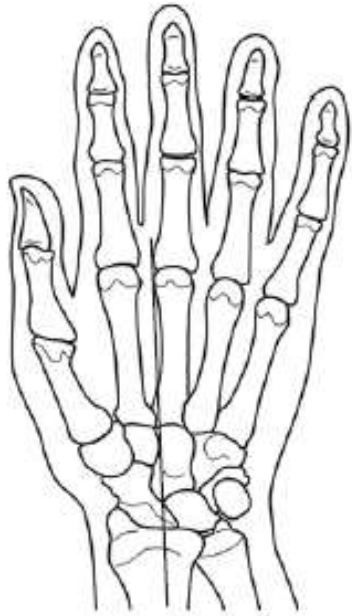

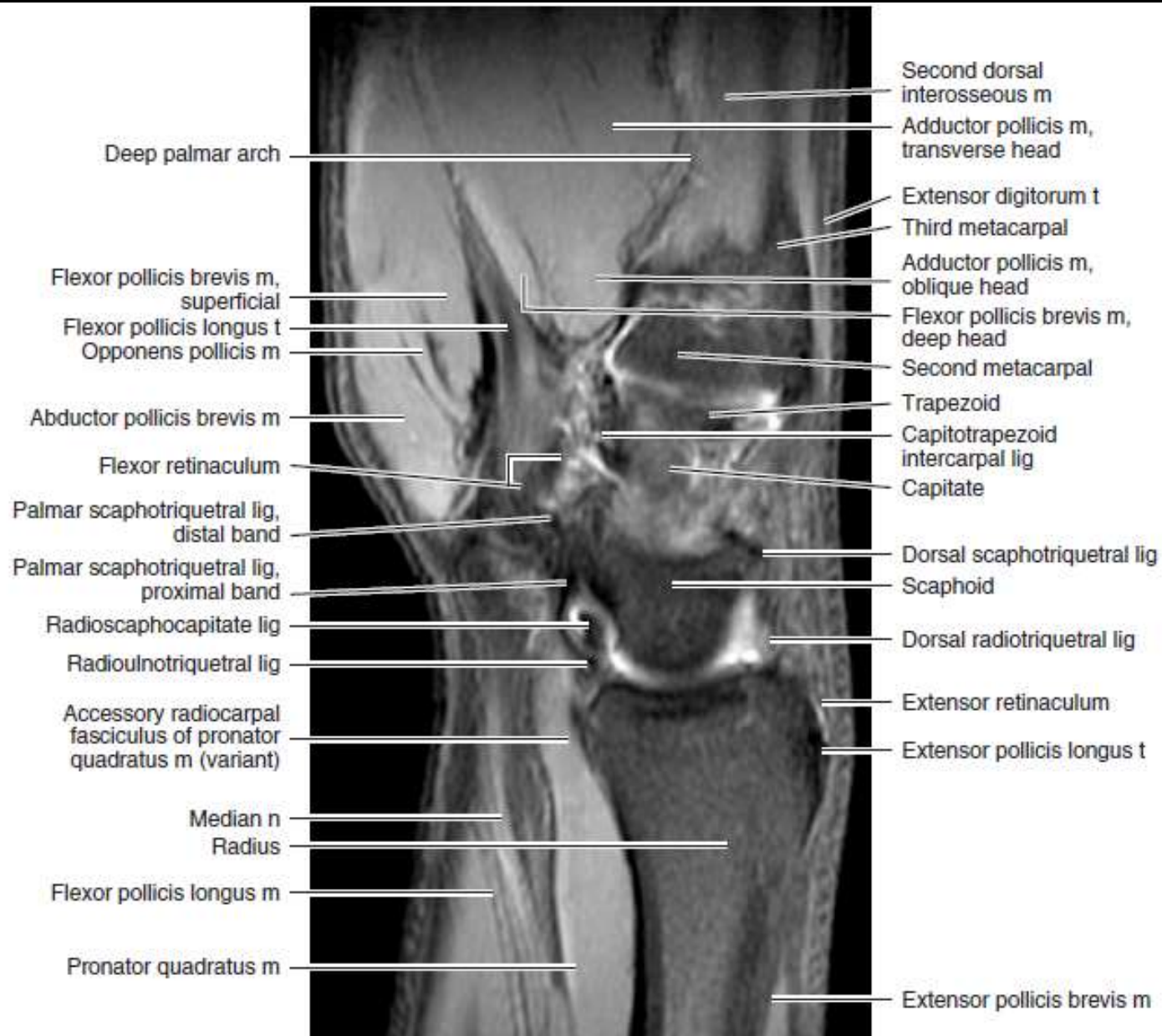

Figure 7.2.7

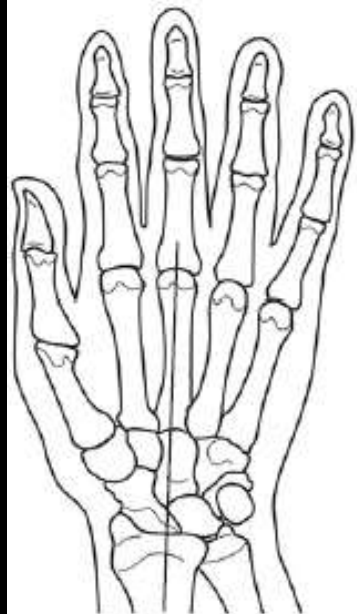

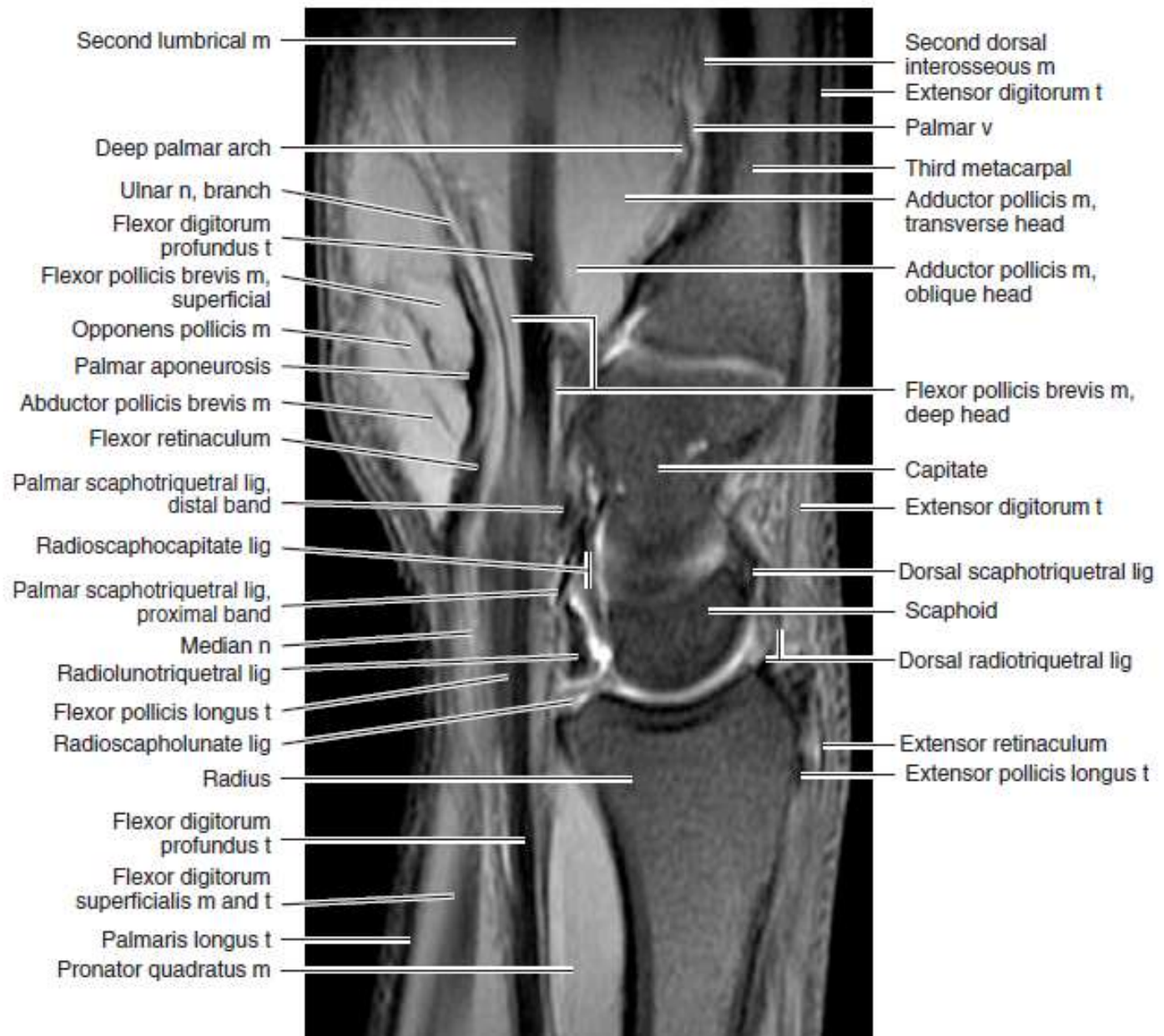

Figure 7.2.8

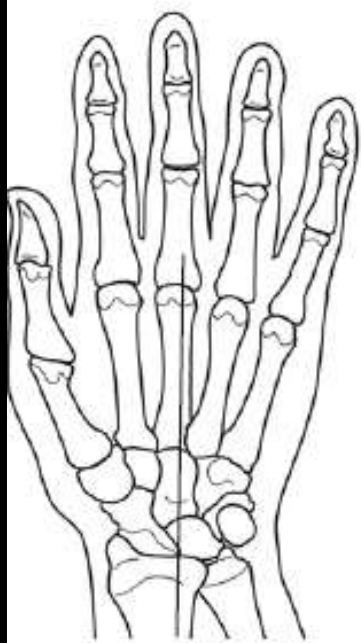

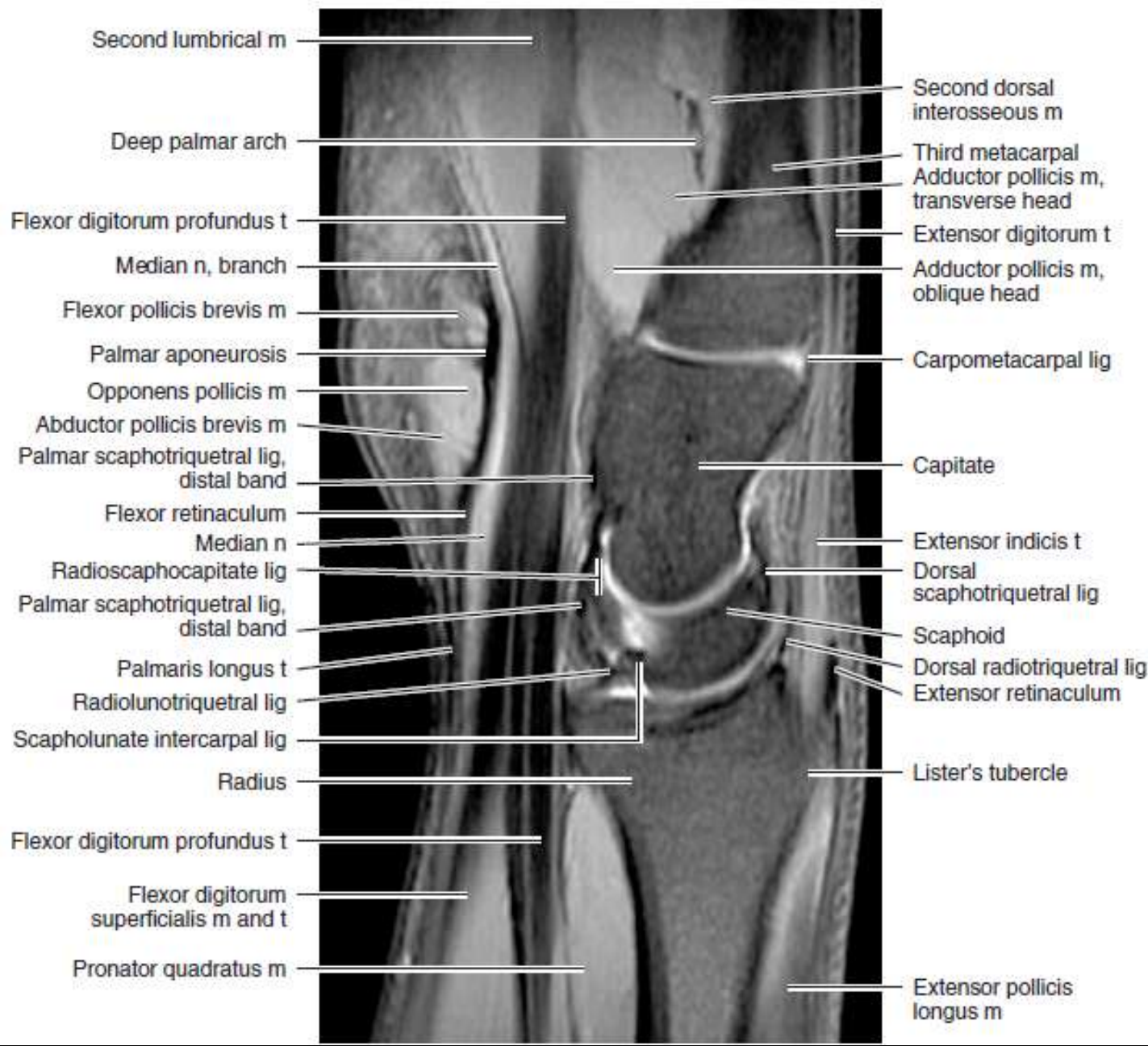

Figure 7.2.9

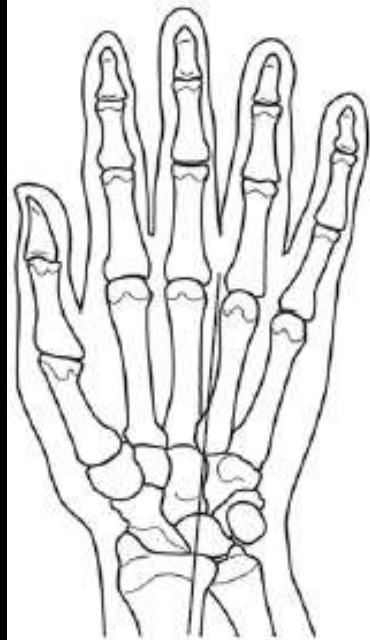

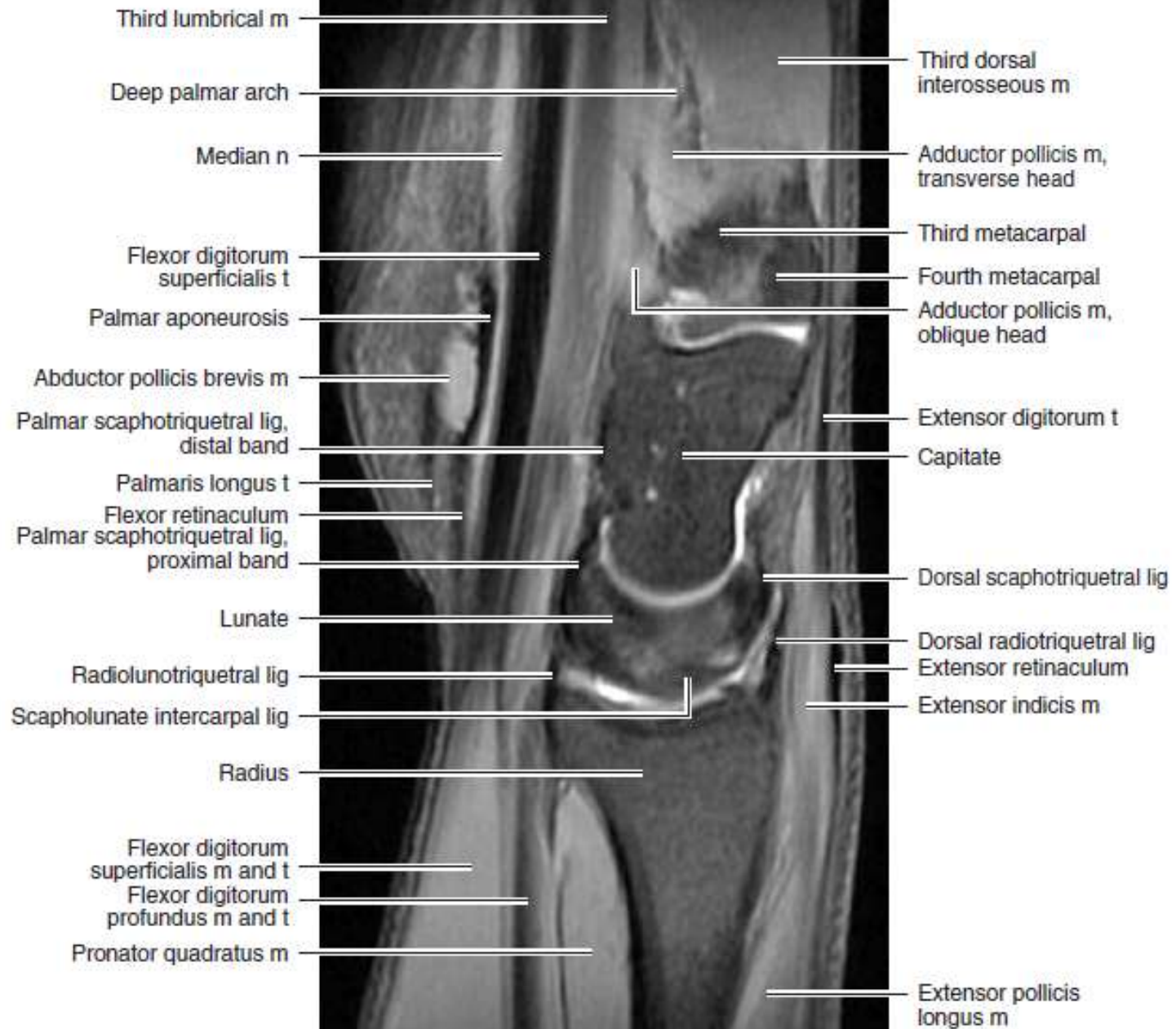

Figure 7.2.10

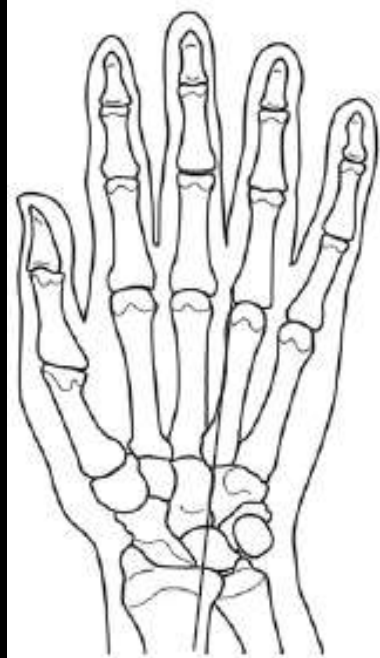

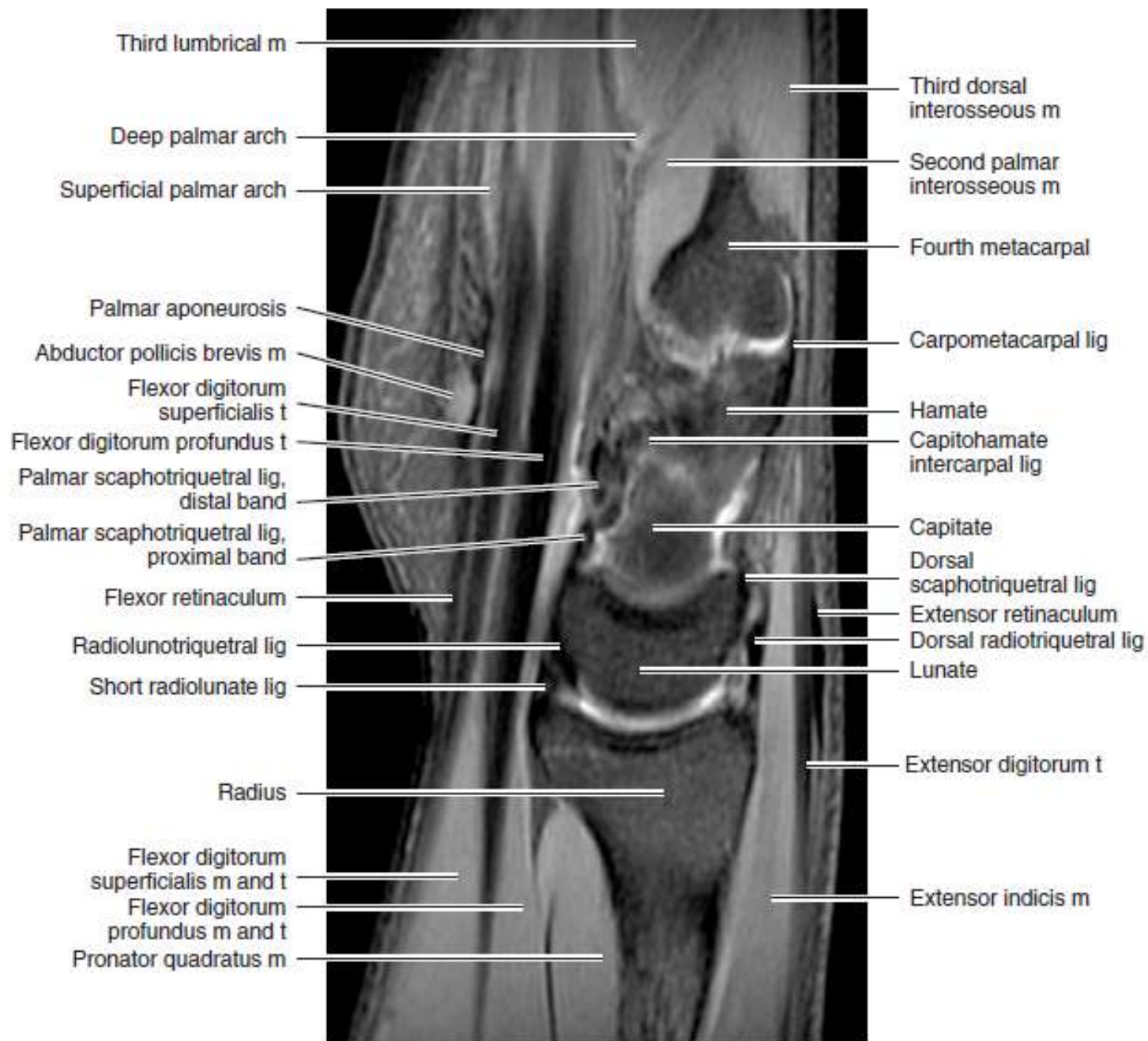

Figure 7.2.11

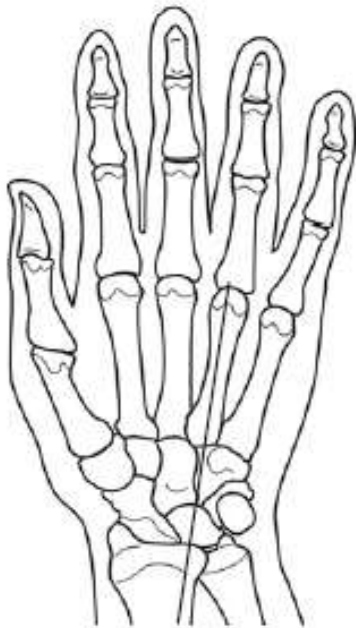

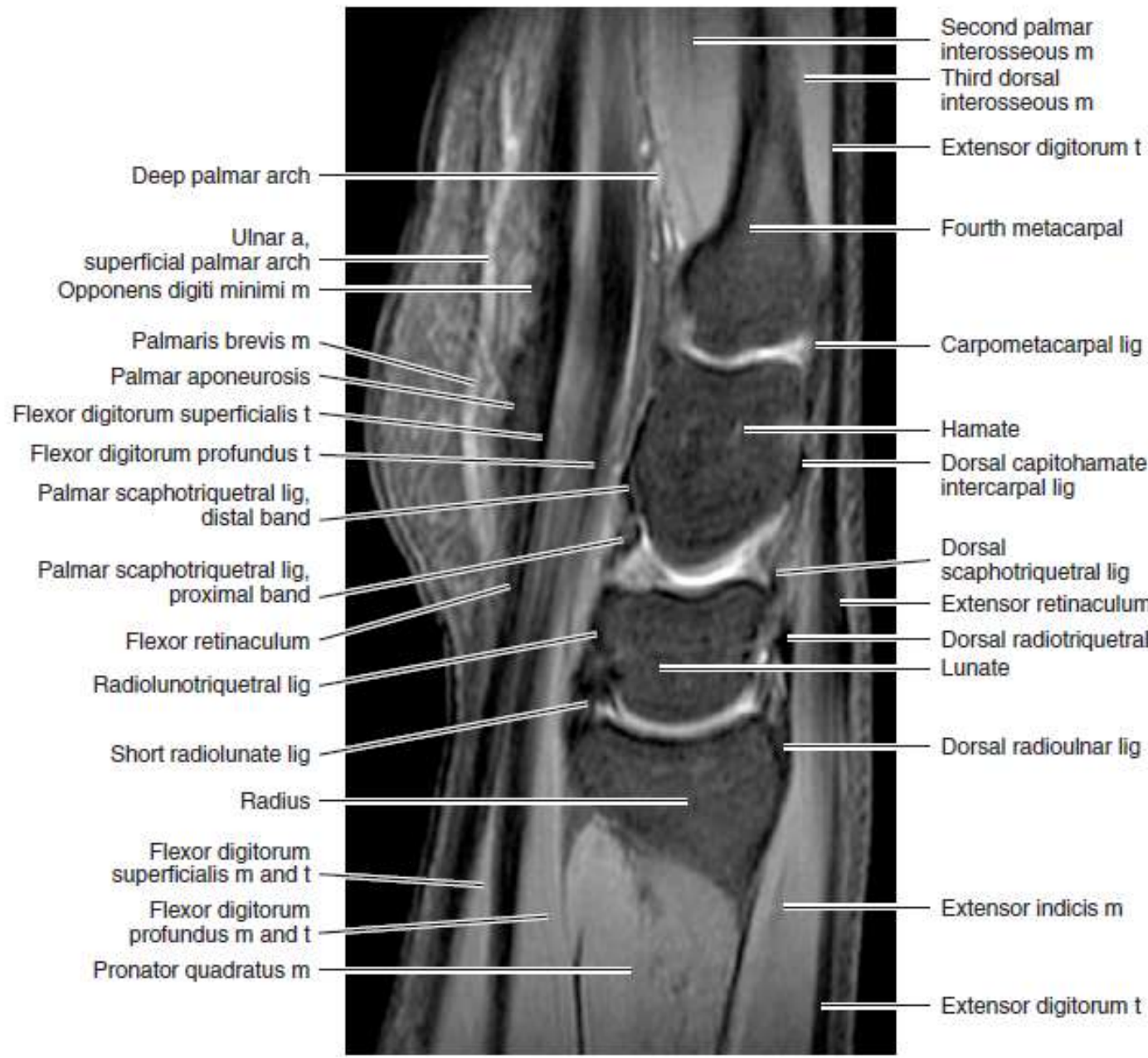

Figure 7.2.12

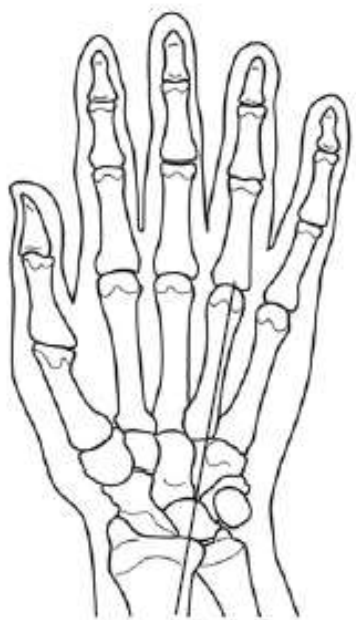

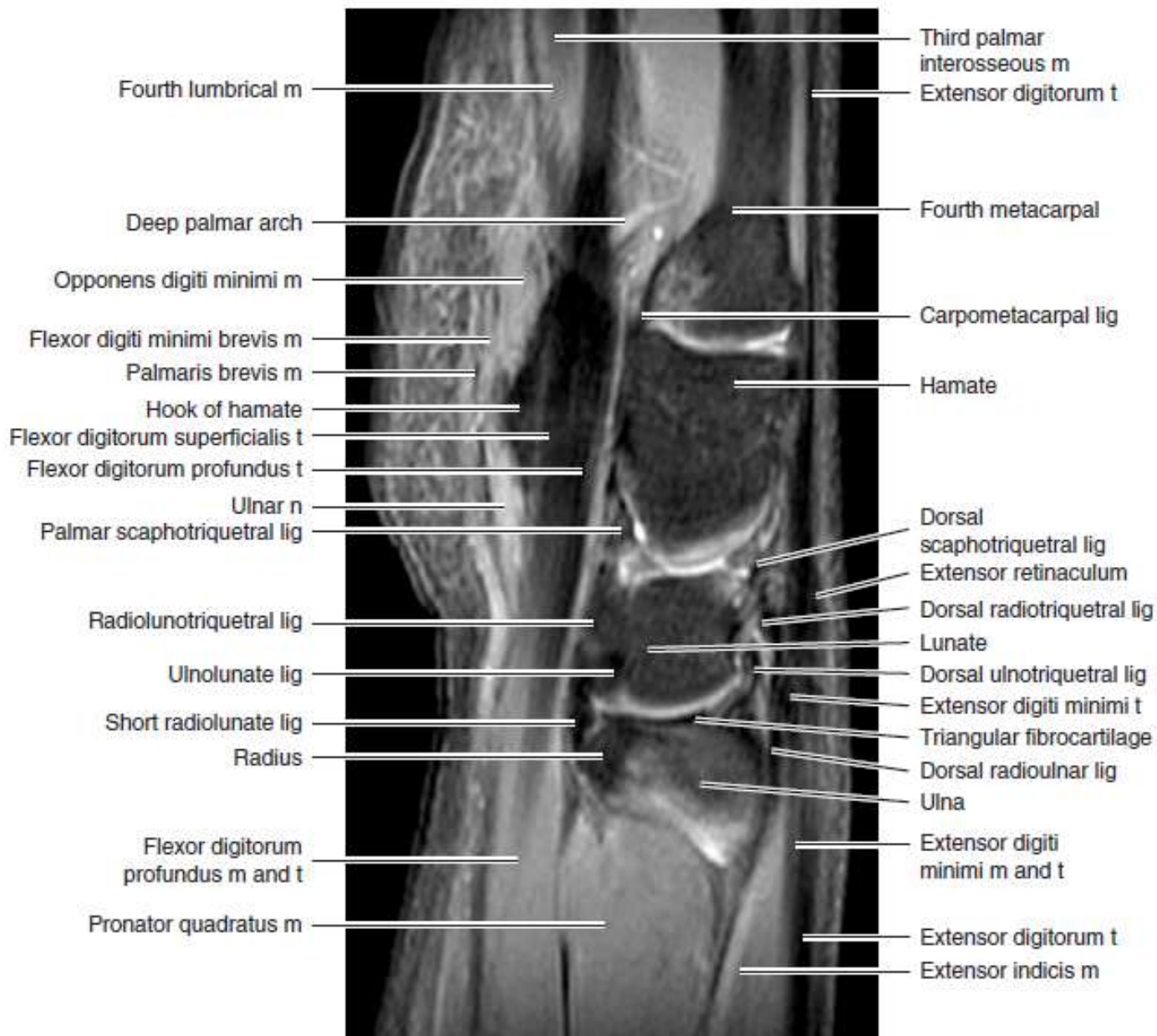

Figure 7.2.13

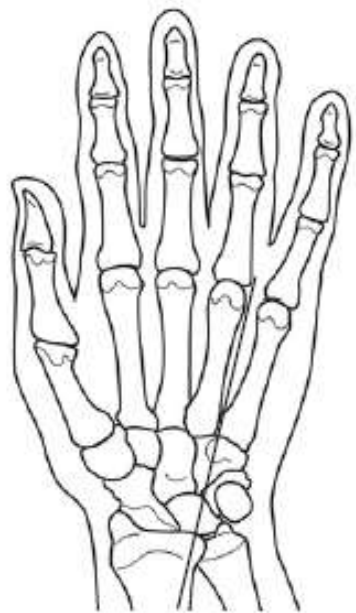

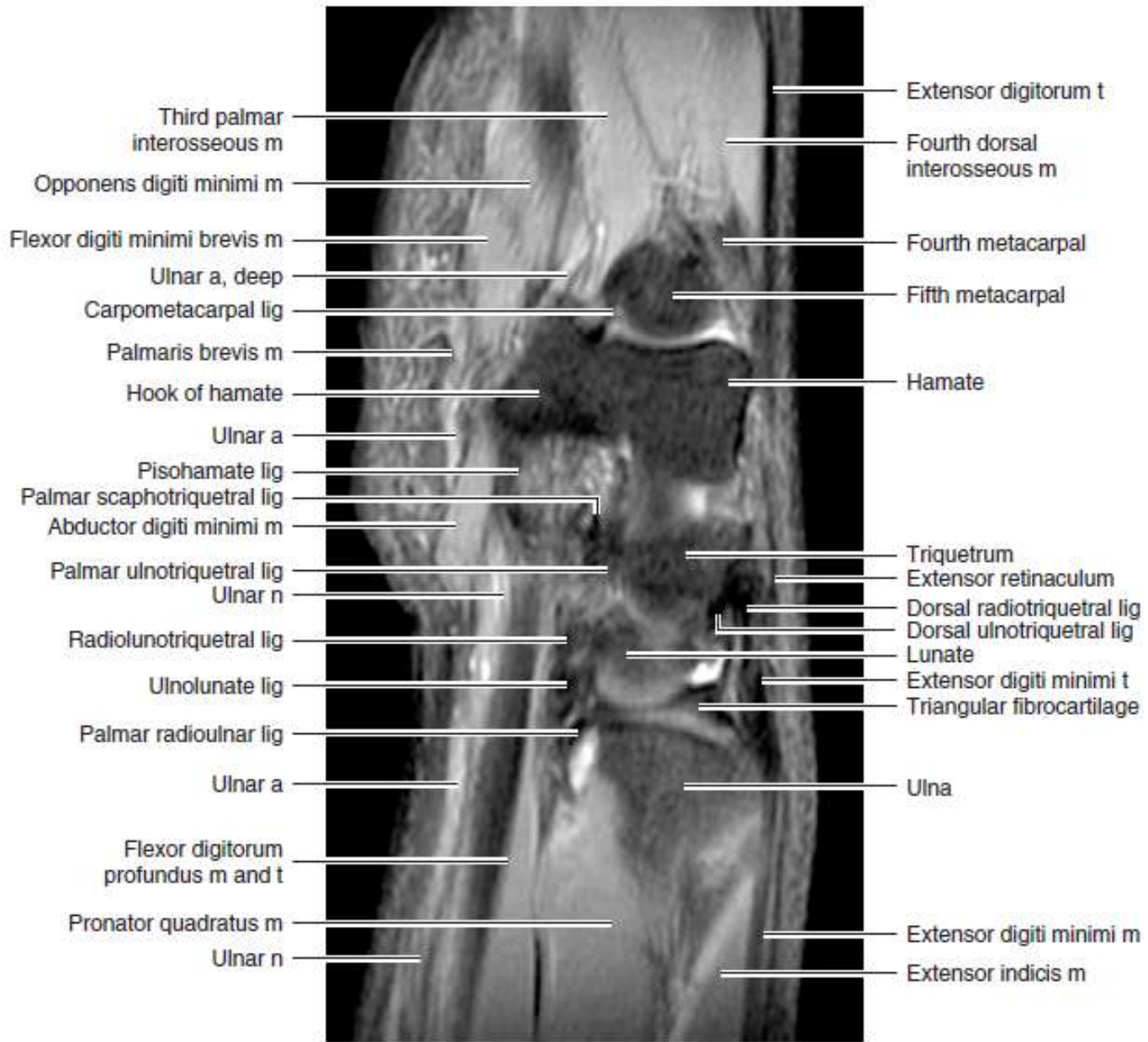

Figure 7.2.14

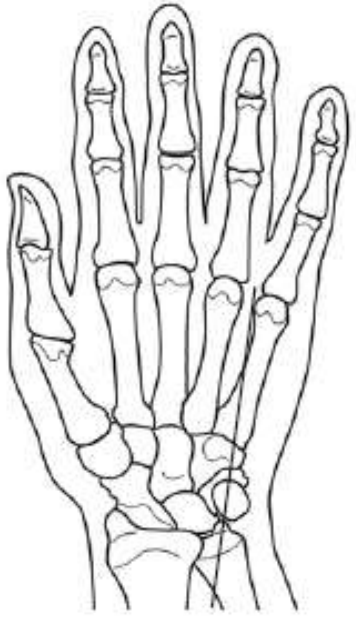

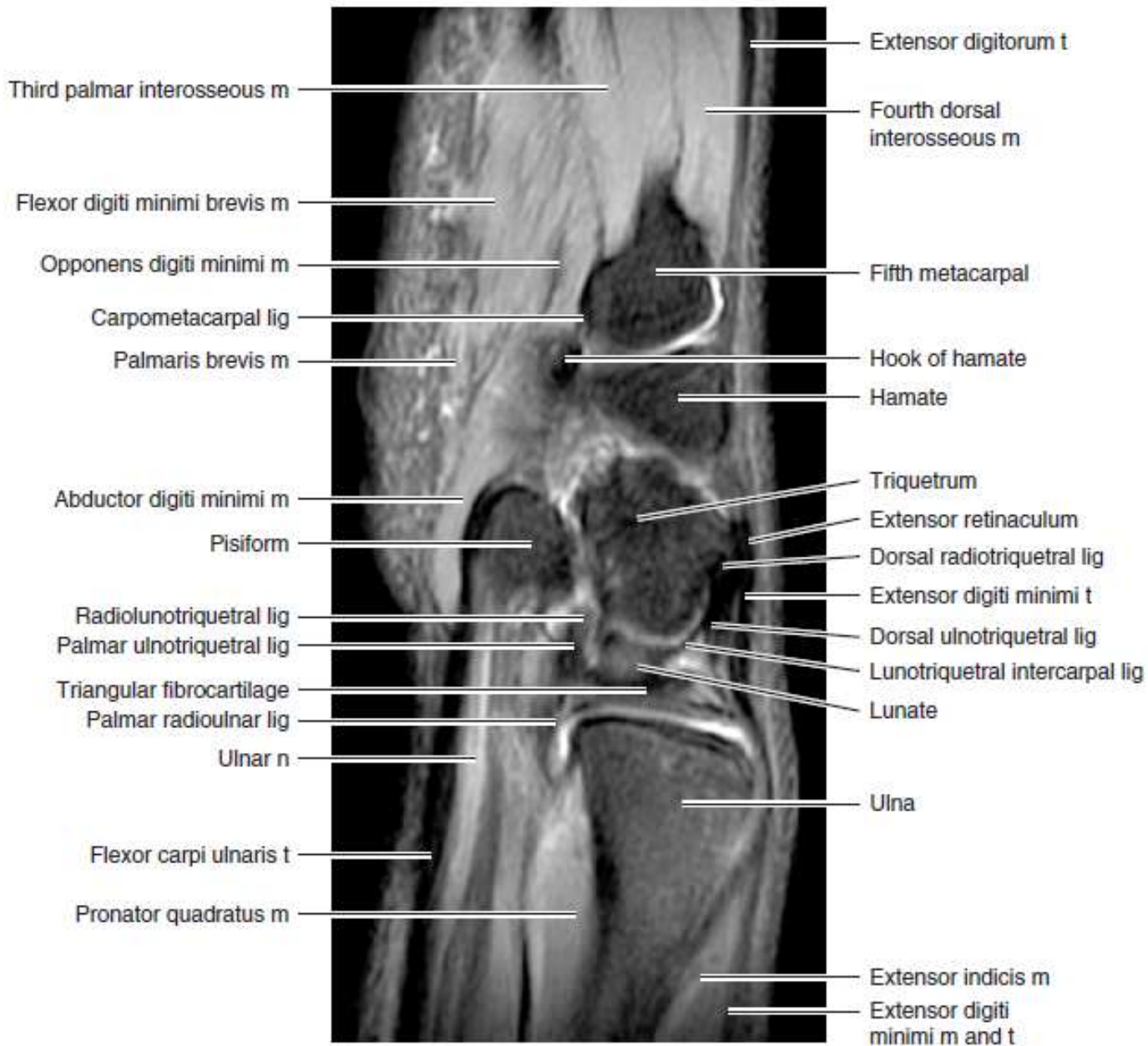

Figure 7.2.15

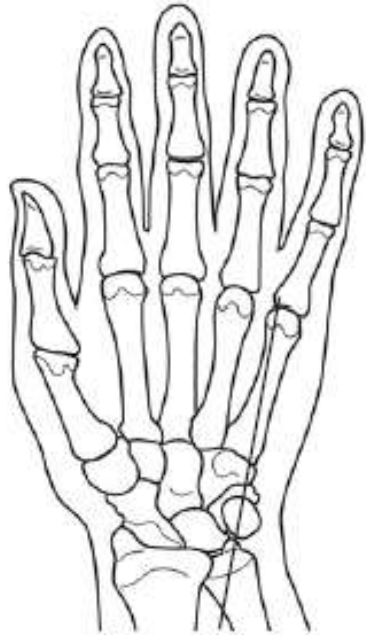

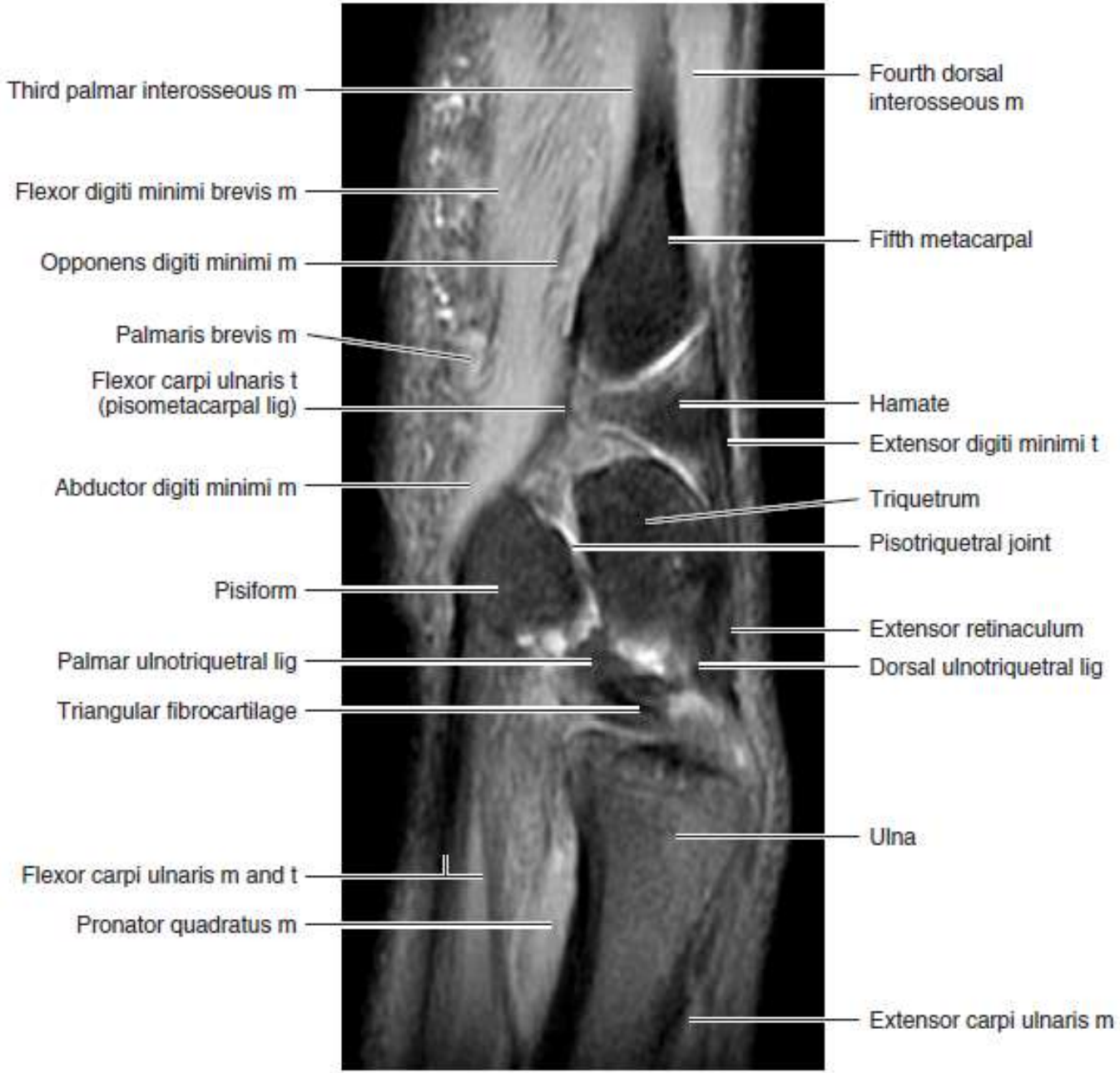

Figure 7.2.16

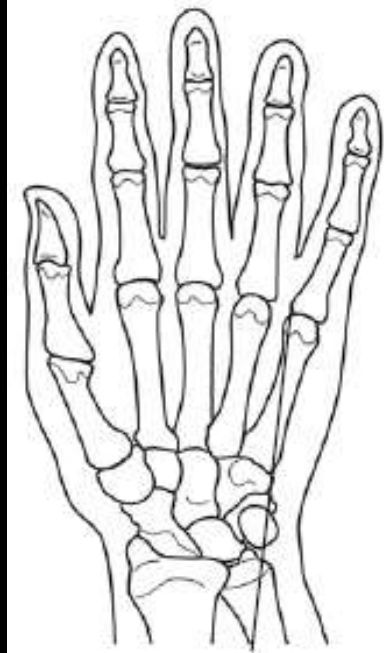

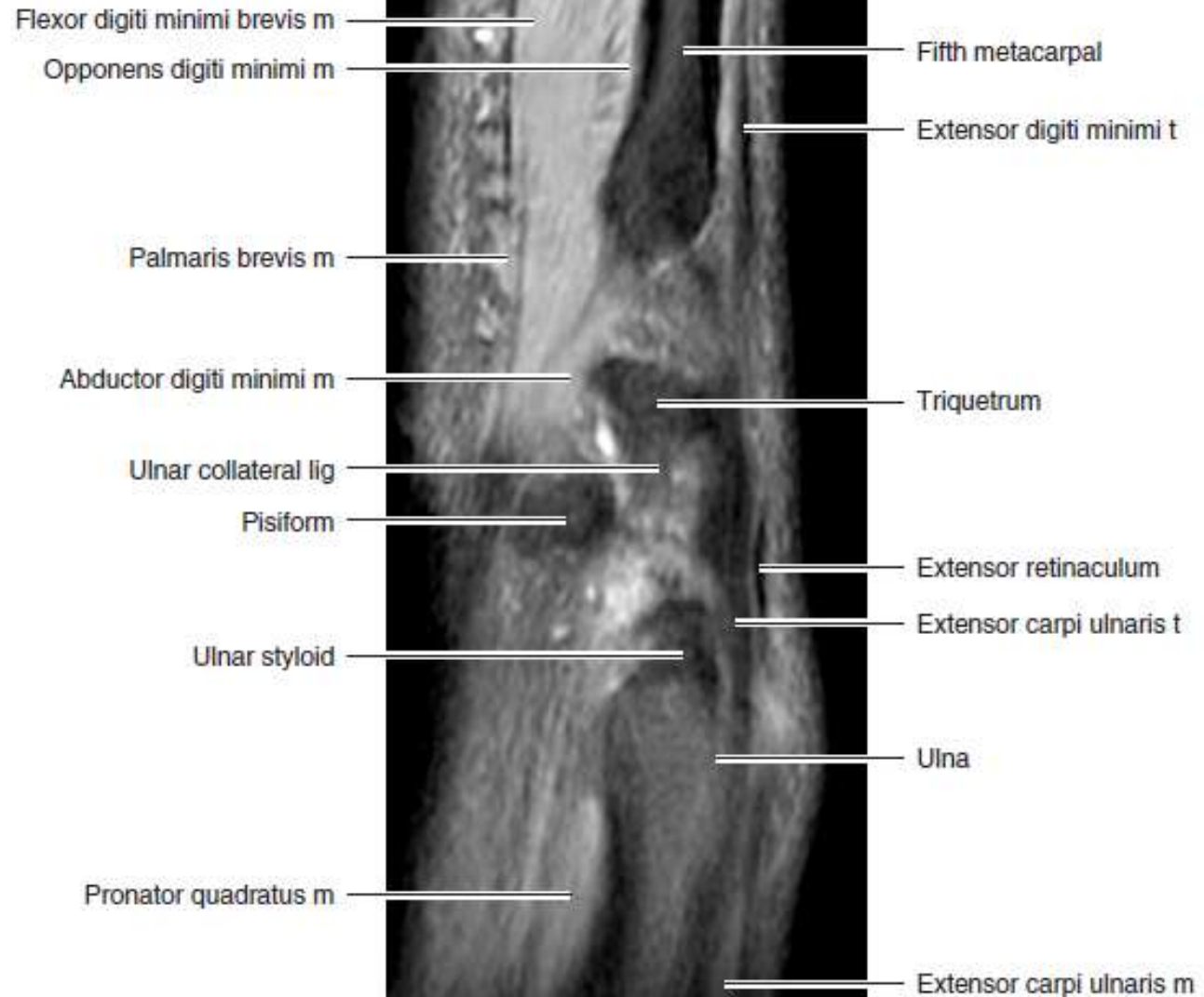

Figure 7.2.17



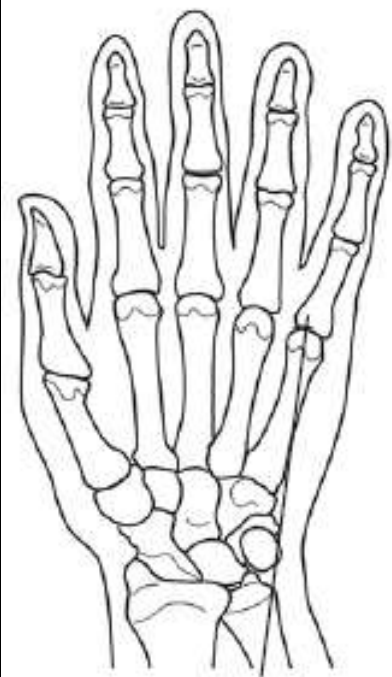

Flexor digiti minimi brevis m

Opponens digiti minimi m

Abductor digiti minimi m

Fifth metacarpal

Extensor digiti minimi t

Base of fifth metacarpal

Extensor carpi ulnaris t

Extensor retinaculum

Ulna

Extensor carpi ulnaris t



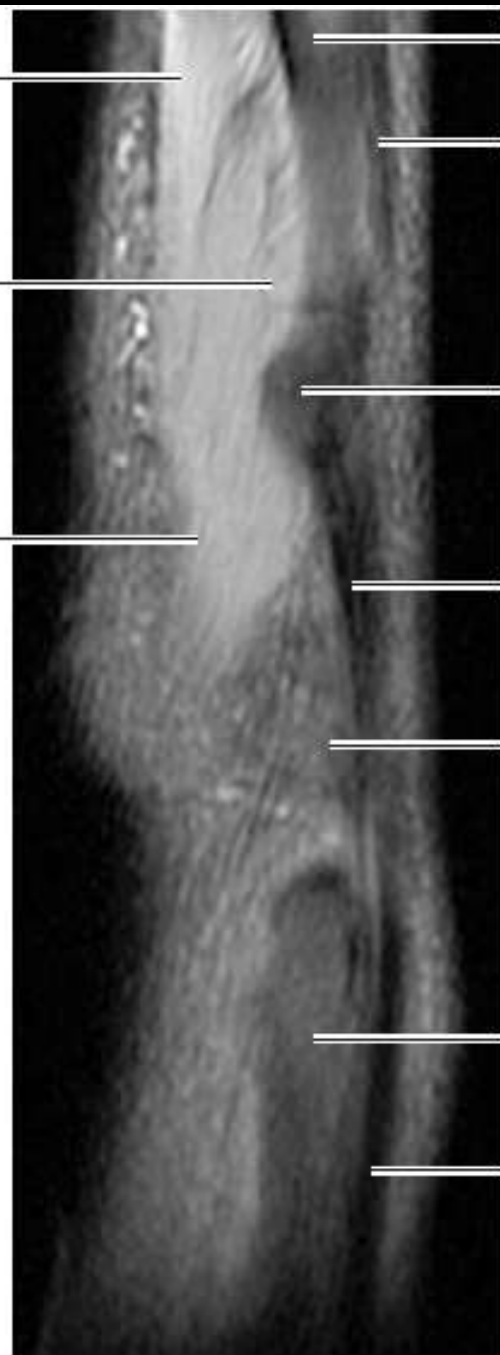

A photograph of a sunset over a mountain range. The sky is filled with soft, pink and orange clouds, with a bright yellow sun partially obscured by a cloud. The mountains in the foreground are dark and silhouetted against the bright sky. The text "Thank You" is overlaid in the center in a white, serif font with a drop shadow.

Thank You